



Reversible cerebral vasoconstriction syndrome after intravenous iron substitution: a case report

Katharina Johanna Müller¹ · Florian Schöberl¹ · Thomas David Fischer² · Moritz Luigi Schmidbauer¹ · Dennis Cem Thunstedt¹ · Katharina Eisenhut³ · Carla Palleis^{1,4,5} · Andreas Straube¹ · Matthias Klein¹

Received: 17 December 2021 / Revised: 3 February 2022 / Accepted: 3 February 2022
© The Author(s) 2022

Dear Sirs,

Reversible cerebral vasoconstriction syndrome (RCVS) is an important differential diagnosis in patients with acute onset thunderclap headache [1, 2]. Clinical presentation includes sudden onset of most intense headache and may be accompanied by unspecific symptoms such as altered mental state, nausea, photo- or phonosensitivity or dizziness [2]. It predominantly affects women with a female/male ratio of approximately 2:1 and mean age at 42 to 44 years [2]. RCVS can occur in the context of various conditions such as pregnancy, eclampsia, migraine and sexual activity [1]. Furthermore, it has been shown to be associated with multiple vasoactive and immunosuppressive substances such as triptans, selective serotonin reuptake inhibitors, erythrocyte transfusions, amphetamine derivatives, epinephrine, tacrolimus etc. [1]. Among others, differential diagnosis include subarachnoid haemorrhage and posterior reversible encephalopathy syndrome (PRES), primary angiitis of the CNS, cerebral venous sinus thrombosis and migraine [1]. Because the differential is broad and potentially life threatening, a rapid evaluation including CT angiography and lumbar puncture

is needed. While pathophysiology of RCVS is still not well understood current hypothesis propose that the dysregulation of vascular tone might result from a complex interaction of sympathetic overactivity and endothelial dysfunction [1]. However epidemiologic evidence to proof a causal relationship is still lacking [2].

A 38-year-old Caucasian female nurse presented to our emergency department with persistent holocephalic headache after having had a first abrupt episode of thunderclap headache two weeks prior to admission. That first episode of thunderclap headache started 20 min after she was substituted with intravenous iron (i.e. 1000 mg Ferric Carboxymaltose) for the first time in order to treat chronic iron deficiency anemia (see Fig. 1). The thunderclap headache lasted 45 min in total with accompanying dizziness and disorientation. The thunderclap headache was followed by 2 weeks of persistent holocephalic headache with a dull-oppressive character and an intensity of 6/10 (numeric rating scale/NRS). Additional symptoms were dizziness, blurry vision and fatigue. She had a past medical history of iron deficiency anemia, menorrhagia and hypothyroidism, her medication included l-thyroxine and previously oral iron [ferrous (II) glycine sulphate complex]. She was an active smoker with 8 pack years and denied the use of alcohol or illicit drugs. There was no past medical history of migraine or other primary headache syndromes. Family history was significant for cerebrovascular disease (ischemic stroke of unknown etiology of her mother at the age of 55).

Examination showed obesity grade I (BMI 31.1), the neurologic examination was unremarkable. Electrocardiogram detected sinus rhythm at a heart rate of 96/min without any further abnormalities. Blood pressure was slightly elevated with 149/82 mmHg. Laboratory test results showed hypochromic, microcytic anemia [hemoglobin 10.1 g/dl, mean corpuscular hemoglobin (MCH) of 78.7 pg, mean corpuscular volume (MCV) of 25.2 pg] and an elevated red cell distribution width (RDW) of 19.5%.

✉ Katharina Johanna Müller
Katharina.Mueller@med.uni-muenchen.de

¹ Department of Neurology, University Hospital Munich, Ludwig-Maximilians-Universität München, Campus Grosshadern, Marchioninistr. 15, 81377 Munich, Germany

² Institute of Neuroradiology, Ludwig-Maximilians-Universität München, Campus Grosshadern, Marchioninistr. 15, 81377 Munich, Germany

³ Institute of Clinical Neuroimmunology, University Hospital and Biomedical Center, Ludwig-Maximilians-Universität München, Marchioninistr. 15, 81377 Munich, Germany

⁴ German Center for Neurodegenerative Diseases (DZNE) Munich, Munich, Germany

⁵ Munich Cluster for Systems Neurology (SyNergy), Munich, Germany

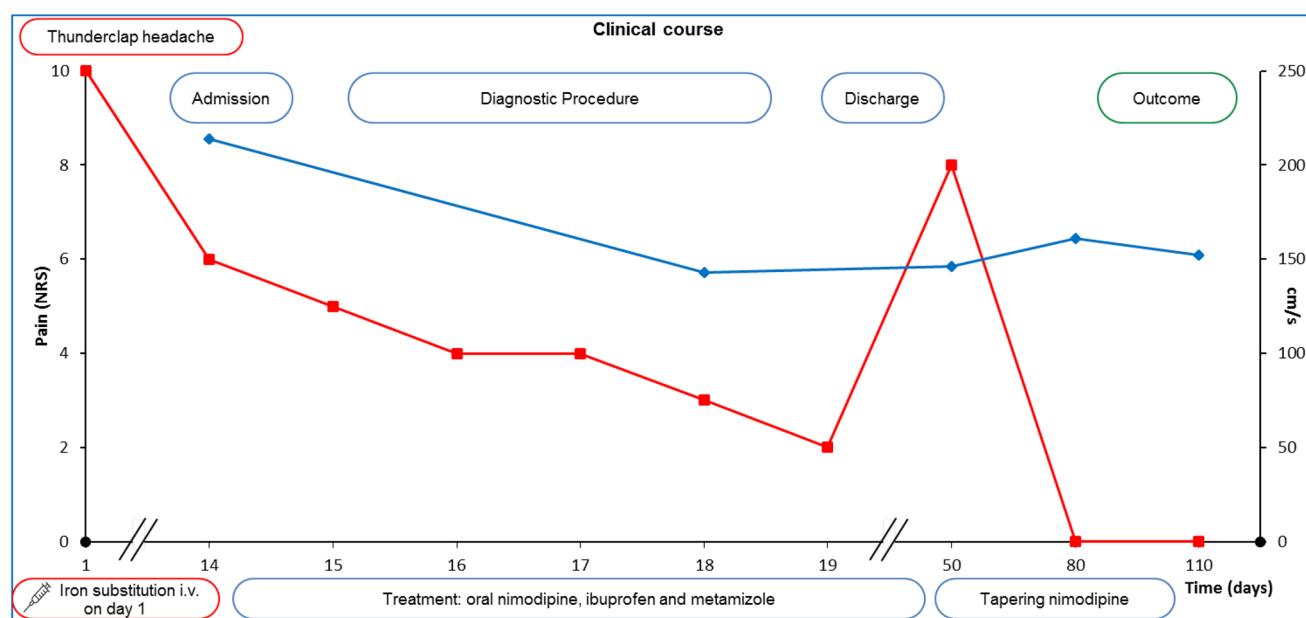

Fig. 1 Clinical timeline of a 38-year-old woman diagnosed with RCVS after i.v. iron substitution, pain level (NRS) depicted in red and intracranial PSV of the left MCA in cm/s in blue

By CSF analysis (performed on admission two weeks after the first episode) subarachnoid haemorrhage was definitely excluded (cell count: $<1/\mu\text{l}$ [$<5/\mu\text{l}$], no erythrocytes, no xanthochromia, no siderophages; protein level: 36 mg/dl [15–45 mg/dl], glucose: 67 mg/dl [55–110 mg/dl, serum glucose 114 mg/dl]). CSF opening pressure was slightly elevated with 31 cmH₂O [6–25cmH₂O].

Multimodal CT scan with CT-angiography revealed multifocal segmental cerebral artery vasoconstriction, predominantly affecting both middle cerebral arteries (MCA) and the P1-segment of the posterior cerebral artery (PCA) (Fig. 2 A–C). Transcranial color-coded duplex sonography (TCCD) showed segmental vasospasms with peak systolic velocity (PSV) values up to 214 cm/s measured in the left MCA M1-segment and an elevated Lindegaard-Index of 3.5. Time-of-flight (TOF) magnetic resonance angiography (performed already under treatment with nimodipine on day 5 after admission) revealed segmental decrease of vessel diameter in the MCA on both sides and in the P1-segment of the left PCA (Fig. 2 D–E). Diffusion-weighted imaging (DWI) revealed no signs of acute infarction, susceptibility-weighted imaging (SWI), gradient echo and T2w-fluid attenuated inversion recovery (T2-FLAIR) sequences showed no evidence of subarachnoid hemorrhage (SAH), sulcal siderosis, microbleeds or cerebral venous sinus thrombosis (CVST). In addition, there were no edema suggestive of additional posterior reversible encephalopathy syndrome (PRES) and no signs rising suspect of intracranial hypertension such as optic nerve sheath edema or an empty sella region. Contrast-enhanced

T1-weighted black-blood vessel wall imaging revealed no suspect of CNS vasculitis.

Combined, RCVS was diagnosed and treatment with oral nimodipine (3×60 mg daily) and additional analgesics (ibuprofen 1200 mg daily and metamizole 3 g daily) was started. Symptoms improved, no further episodes of thunderclap headache occurred at that time and control TCCD showed normalized PSV values after five days (149 cm/s in the left MCA). After discharge, sequential TCCD was performed every four weeks (for 3 months) recording normal PSV values. While tapering oral nimodipine gradually over 10 weeks, the patient experienced one more episode of holocephalic headache with an intensity of 8/10 (NRS), which resolved spontaneously. The symptoms completely resolved within three months and there was no second episode of thunderclap headache (Fig. 1).

To our knowledge, this is the first case describing thunderclap headache and RCVS after intravenous iron substitution in a patient with chronic iron deficiency anemia. The diagnosis of RCVS was established by the combination of the following findings: (i) thunderclap headache, (ii) vasoconstriction on cerebrovascular imaging, and (iii) rule out of subarachnoid haemorrhage by CT and lumbar puncture. A connection to the intravenous iron substitution seems very likely by its timely association in absence of other trigger factors of RCVS.

Iron is a key-element and involved in the regulation of oxygen transport and mitochondrial function acting as a transition-metal ion and as a cofactor in various enzymatic processes (such as ribonucleotide reductase, cytochromes,

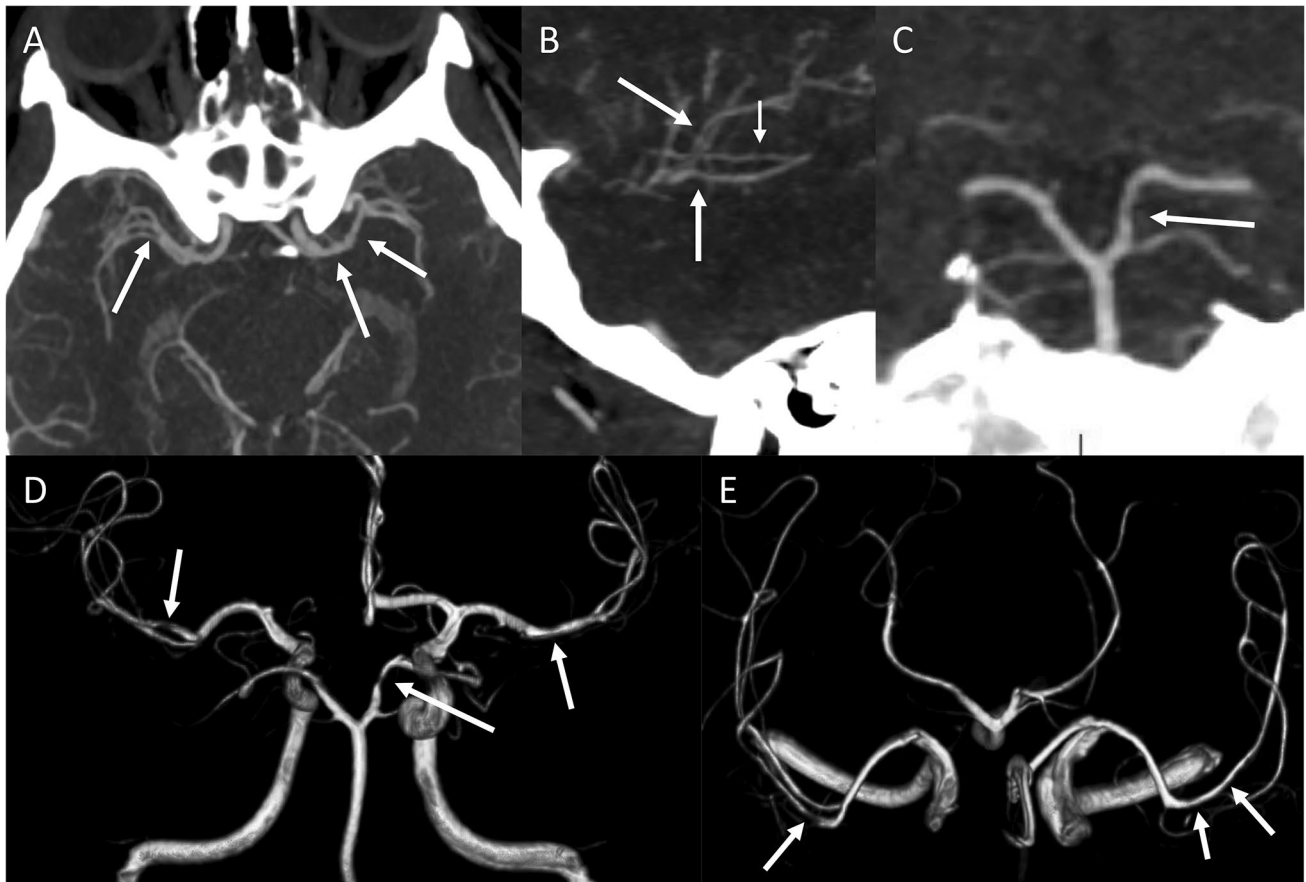

Fig. 2 Maximum intensity projections of brain CT angiography at admission demonstrating distinct irregularities of the brain-supplying arteries suspicious of vasospasm. The mainly involved segments were the M1- (A) and M2-segments (B) of both middle cerebral arteries and the P1-segment of the left posterior cerebral artery (C). 3D-time-

of-flight-MR angiography on day 5 after admission showing persistent multifocal vasospasms in the M1-segment of both medial cerebral arteries (MCA), the P1-segment of the left posterior cerebral artery (D, coronal) and the M2-segment of both MCAs (E, axial)

NADH dehydrogenase) [3]. However it is also a key player regulating oxidative stress by forming and scavenging highly toxic reactive oxygen species (ROS) and reactive nitrogen species (RNS) as well as being a cofactor of lipoxygenases, fatty acid desaturases and superoxide dismutases [3, 4].

Oral and intravenous iron preparations differ regarding the valency of iron ions [ferrous (Fe^{2+}) versus ferric (Fe^{3+}) ions] and their bioavailability, as overall plasma-free and non-transferrin-bound iron is higher after direct intravenous iron administration [5]. Yet, non-transferrin-bound iron has been shown to have dose-dependent toxic effects in chronic renal disease and to be associated with increased oxidative stress, endothelial damage, inflammation and organ failure [6, 7].

Several studies investigated the relationship between iron deficiency anemia, iron substitution and increased oxidative stress: in patients with iron deficiency anemia and chronic renal disease or heart insufficiency intravenous iron administration leads to iron misdistribution and is associated with

a production of oxidants resulting in related complications due to iron overload and oxidative stress [7, 8]. Interestingly an iron overload due to erythrocyte transfusions being associated with RCVS is also shown in a case series of Chinese women with chronic iron deficiency anemia due to menorrhagia or chronic renal disease [9]. The hypothesis of oxidative stress being involved in the pathophysiology of RCVS is supported by an investigation of biomarkers for oxidative stress showing increased levels of 8-Iso-prostaglandin- $\text{F}2\alpha$ in RCVS patients (8-Iso-prostaglandin- $\text{F}2\alpha$ is a stable marker for oxidative stress originating from the peroxidation of arachidonic acid and acts as a strong vasoconstrictor) [10].

Up to now, there is limited data on the role of ferrous (Fe^{2+}) and ferric (Fe^{3+}) ions in vasoconstrictive syndromes: iron ions have been shown to have vasoconstrictive effects itself on the aortal system and on cerebral arteries in experimental studies [11, 12] and iron homeostasis and redox status play a key role in developing pulmonary arterial

hypertension [13]. Furthermore in patients with SAH the accumulation of unbound redox-active iron has shown to be correlated with incident cerebral vasospasm [14]. Thus, iron substitution might contribute in the occurrence of cerebral vasospasms leading to RCVS.

New insights in the effect of iron in the pathophysiology of intracranial vasospasm could also be interesting for iron-binding treatment options of patients with SAH and vasospasms: in a previous study of rabbits with SAH and intracranial vasospasm the use of iron chelators reduced vasospasm by decreasing oxidative stress and endothelial cell death [15]. In primates with SAH the treatment with ferrous iron chelators prevented delayed intracranial vasospasm [16].

Furthermore, cigarette smoke exposure promotes free radical-mediated oxidative stress and is linked to endothelial dysfunction, inflammation and atherosclerosis and thus is an important cause of vascular disease [17]. Therefore, smoking might be an additional factor contributing to endothelial damage and vascular tone dysregulation in our patient.

Still, it remains unclear why the CSF opening pressure was slightly increased in our patient. The initially seen elevation of CSF opening pressure could be caused by overweight, and there have been cases reporting increased CSF pressure due to iron deficiency anemia [18, 19]. Furthermore, RCVS is known to be associated with PRES, which in turn can result in intracranial hypertension [1]. In our patient, PRES was not evident on MRI—but changes might be subtle and were possibly not present on the MRI any more as onset of the symptoms was 2 weeks prior to admission of the patient. Since the symptoms (acute severe headache) as well as the clinical and radiographic constellation were neither suggestive of intracranial hypertension nor typical MRI abnormalities reported in patients with intracranial hypertension, we saw no indication for further diagnostics and particularly treatment.

Our case might give a new perspective into the underlying pathophysiology of RCVS that is probably more frequent than previously thought. An increased understanding of the role of iron homeostasis in the regulation of cerebral vascular tone and spasms is necessary and may lead to novel insights into etiology and treatment options for RCVS. Further investigations are warranted to disentangle the complex interplay of iron homeostasis, redox balance and endothelial function in the pathophysiology of RCVS.

Acknowledgements None.

Author contributions KJM: conceptualization; resources; data curation; writing-original draft; writing-review and editing. FS: writing-review and editing. TDF: resources; data curation; image data processing; visualization; writing-review and editing. MLS: writing-review and editing. DCT: writing-review and editing; KE: writing-review

and editing; CP: writing-review and editing; AS: conceptualization; writing-review and editing. MK: methodology; supervision; writing-review and editing.

Funding Open Access funding enabled and organized by Projekt DEAL.

Declarations

Conflicts of interest The authors report no conflicts of interest.

Ethical approval Written informed consent in respect of this case report was obtained in accordance with the Declaration of Helsinki. No ethics board approval was required for this case report.

Open Access This article is licensed under a Creative Commons Attribution 4.0 International License, which permits use, sharing, adaptation, distribution and reproduction in any medium or format, as long as you give appropriate credit to the original author(s) and the source, provide a link to the Creative Commons licence, and indicate if changes were made. The images or other third party material in this article are included in the article's Creative Commons licence, unless indicated otherwise in a credit line to the material. If material is not included in the article's Creative Commons licence and your intended use is not permitted by statutory regulation or exceeds the permitted use, you will need to obtain permission directly from the copyright holder. To view a copy of this licence, visit <http://creativecommons.org/licenses/by/4.0/>.

References

1. Ducros A (2012) Reversible cerebral vasoconstriction syndrome. *Lancet Neurol* 11:906–917
2. Ducros A (2014) Reversible cerebral vasoconstriction syndrome. *Handb Clin Neurol* 121:1725–1741
3. Galaris D, Barbouti A, Pantopoulos K (2019) Iron homeostasis and oxidative stress: an intimate relationship. *Biochim Biophys Acta BBA-Mol Cell Res* 1866:118535
4. Dixon SJ, Stockwell BR (2014) The role of iron and reactive oxygen species in cell death. *Nat Chem Biol* 10:9–17
5. Sengolte G, Horl WH, Sunder-Plassmann G (2005) Intravenous iron therapy: well-tolerated, yet not harmless. *Eur J Clin Invest* 35:46–51
6. Bishu K, Agarwal R (2006) Acute injury with intravenous iron and concerns regarding long-term safety. *Clin J Am Soc Nephrol* 1:S19–S23
7. Sengolte G, Rainer V, Kletzmayer J et al (2004) Dose-dependent effect of parenteral iron therapy on bleomycin-detectable iron in immune apheresis patients. *Kidney Int* 66:295–302
8. Nakanishi T, Kuragano T, Nanami M, Nagasawa Y, Hasuike Y (2019) Misdistribution of iron and oxidative stress in chronic kidney disease. *Free Radic Biol Med* 133:248–253
9. Liang H, Xu Z, Zheng Z, Lou H, Yue W (2015) Reversible cerebral vasoconstriction syndrome following red blood cells transfusion: a case series of 7 patients. *Orphanet J Rare Dis* 10:47
10. Chen S-P, Chung Y-T, Liu T-Y, Wang Y-F, Fuh J-L, Wang S-J (2013) Oxidative stress and increased formation of vasoconstricting F2-isoprostanes in patients with reversible cerebral vasoconstriction syndrome. *Free Radic Biol Med* 61:243–248
11. Kuang W, Chen Y-Y, Shen Y-L, Xia Q (2003) Effect of iron on vasoconstriction in the isolated rat aorta. *Sheng Li Xue Bao* 55:273–277

12. Fox JL (1979) Intracranial vasospasm: a study with iron compounds. *Surg Neurol* 11:363–368
13. Robinson JC, Graham BB, Rouault TC, Tudor RM (2014) The crossroads of iron with hypoxia and cellular metabolism. Implications in the pathobiology of pulmonary hypertension. *Am J Respir Cell Mol Biol* 51:721–729
14. Gomes JA, Selim M, Coteleur A et al (2014) Brain iron metabolism and brain injury following subarachnoid hemorrhage: iCeFISH-pilot (CSF iron in SAH). *Neurocrit Care* 21:285–293
15. Yu Y, Lin Z, Yin Y, Zhao J (2014) The ferric iron chelator 2,2'-dipyridyl attenuates basilar artery vasospasm and improves neurological function after subarachnoid hemorrhage in rabbits. *Neurol Sci Off J Ital Neurol Soc Ital Soc Clin Neurophysiol* 35:1413–1419
16. Horky LL, Pluta RM, Boock RJ, Oldfield EH (1998) Role of ferrous iron chelator 2,2'-dipyridyl in preventing delayed vasospasm in a primate model of subarachnoid hemorrhage. *J Neurosurg* 88:298–303
17. Grassi D, Desideri G, Ferri L, Aggio A, Tiberti S, Ferri C (2010) Oxidative stress and endothelial dysfunction: say NO to cigarette smoking! *Curr Pharm Des* 16:2539–2550
18. Mollan SP, Ball AK, Sinclair AJ et al (2009) Idiopathic intracranial hypertension associated with iron deficiency anaemia: a lesson for management. *Eur Neurol* 62:105–108
19. Sim PY, Taribagil P, Woollacott IOC, Rashid S, Kidd DP (2021) Idiopathic intracranial hypertension presenting as iron deficiency anemia: a case report. *J Med Case Reports* 15:45