



# The deltoid muscle and the pattern of paresis in ALS

Albert Ludolph<sup>1,2</sup> · Veronika Klose<sup>2</sup> · Jens Dreyhaupt<sup>3</sup> · Kelly Del Tredici<sup>4</sup> · Heiko Braak<sup>4</sup>

Received: 18 November 2024 / Revised: 27 January 2025 / Accepted: 30 January 2025 / Published online: 6 March 2025  
© The Author(s) 2025

## Abstract

There is neuroanatomical and clinical evidence that the corticospinal tract governs the patterns of pareses in sporadic ALS. These patterns are mirrored by phylogenetically young monosynaptic corticomotor neuronal connections. It is well known that, clinically, dysfunction of the deltoid muscle contributes considerably to the early disability of the ALS patient. In this study, we prospectively compared the degree of pareses of the deltoid muscle with the triceps and biceps brachii in  $N=71$  patients (426 muscles). We could show that the extent of involvement of the deltoid muscle early in the disease process resembles that of the biceps rather than the triceps brachii. This pattern is consistent with functional data of the corticospinal monosynaptic connectivity of all three muscles.

**Keywords** Amyotrophic lateral sclerosis · Biceps · Corticomotorneuronal · Deltoid · Monosynaptic · Pattern of paresis

## Introduction

It has long been suspected [8, 22, 32] but also supported by human and non-human primate studies that the patterns of pareses in amyotrophic lateral sclerosis (ALS) reflect the distribution and strength of monosynaptic corticobulbar and corticospinal connections (corticomotoneuronal fibers) [1, 2, 4, 6, 11, 15, 18, 24, 28]. This is clinically true for the small hand muscles [10, 32], the muscles responsible for more proximal arm movements [14, 16, 17], but also for other muscle groups, including the leg muscles [9, 19]. Since, in particular, the deltoid muscle is likely affected early in the ALS clinical disease process [10], we tried to systematically probe this observation in a prospective study and to compare the degree of pareses with two neighboring muscles—one that is densely supplied with direct monosynaptic

connections (biceps brachii) and the other (triceps brachii) less densely supplied with corticomotoneuronal fibers [14, 20]. Here, we show that the degree of paresis of the deltoid muscle closely resembles the biceps more than the triceps brachii.

## Patients and methods

### Patients

$N=71$  patients were examined in the outpatient clinic of the Department of Neurology at the University of Ulm and diagnosed prospectively according to the El Escorial Criteria [3] by a board-certified neurologist (ACL) between April and November 2023. Each patient was thoroughly examined using a routine documentation system that included muscle strength of specific muscle groups according to the British Medical Research Council (BMRC) scale [12, 21], as described previously [20]. In the present study, deltoid muscle strength was added to the existing routine examination. The study was performed in compliance with the ethical principles originating in the latest version of the Declaration of Helsinki and approved by the local institutional ethics board (references 11/10 and 19/12). Informed written consent was obtained from all participating patients.

✉ Albert Ludolph  
albert.ludolph@rku.de

<sup>1</sup> Department of Neurology, Ulm University, Oberer Eselsberg 45, 89081 Ulm, Germany

<sup>2</sup> German Center of Neurodegenerative Diseases, Ulm Site, Ulm, Germany

<sup>3</sup> Institute of Epidemiology and Medical Biometry, Ulm University, Helmholtzstraße 22, 89081 Ulm, Germany

<sup>4</sup> Clinical Neuroanatomy, Department of Neurology, Center for Biomedical Research, Ulm University, Helmholtzstraße 8/1, 89081 Ulm, Germany

## Pattern of muscle weakness (paresis)

In all patients, muscle strength was compared following physical examination and testing of the deltoid, biceps brachii, and triceps brachii muscles (Fig. 1). The strength of the deltoid was tested by asking the patient to perform arm abduction along the frontal plane. In so doing, the patient mainly innervated the intermediate or acromial fibers of the deltoid (“lateral deltoid”).

## Statistics

For statistical analysis, we used the chi-square test to find significance in categorical and the *t*-test in continuous variables. We tested the MRC measurements of muscle strength using the Sharpino–Wilk test on the normal distribution. Due to non-normal distributed data, the Wilcoxon rank sum test was used to investigate significant differences between the three muscle groups. Since the right and left sides did not show significant differences, they were pooled together to obtain greater power. Furthermore, we analyzed the correlations using Spearman’s correlation test.

A result was considered significant when the *p*-value was  $<0.05$ . To account for multiple testing, the Bonferroni adjustment was applied to each *p*-value. Statistical analyses and the creation of figures were performed using the R software for statistical computing (version 4.2.2, [www.r-project.org](http://www.r-project.org)).

## Results

The average age of the entire cohort ( $N=71$ , Table 1) at the time of examination was 63.2 years (standard deviation, SD, 12 years) with an age of onset of 61.5 years (SD

12.4 years). The female/male ratio was 45:55% in the entire cohort, bulbar onset was observed in 20 individuals, whereas spinal onset was observed in 46 cases. Two out of 71 had a positive family history of ALS. BMI at onset was 25.9 (SD 3.45), whereas at the time of examination, it was 24.7 (SD 3.3). The mean Amyotrophic Lateral Sclerosis Functional Rating Scale (ALS/FRS) score at the time of testing was 41.3 (SD 3.83).

$n=38$  patients, including 17 males and 21 females with a mean age of 66.5 years (SD 8.75), displayed no paresis in the biceps, triceps brachii, or deltoid muscle (Table 1). Seventeen patients reported spinal onset of disease, 17 bulbar, three thoracic onsets, and in one patient the site of onset remained uncertain retrospectively. No patients showed a positive family history. In this group, the patient’s BMI decreased on average by 5% following disease onset.

$n=33$  patients, including individuals displaying at least weakness in one muscle of the six target muscles (BMRC  $<5$ ) (Table 1), had a somewhat earlier age of onset (57.8 years, SD 14.1) than the previous group. They were also younger at the time of examination. Both differences were statistically significant ( $p=0.019$  and  $p=0.012$ ; Chi-square-test).

Not surprisingly, we saw more patients with a spinal onset in the second group ( $n=29$ ), whereas only three had bulbar onset. In this group, we saw two patients with a positive family history; loss of BMI after disease onset was 4%. The ALS/FRS scores of both groups were comparable (41.7 versus 40.8;  $p=0.46$ , *t*-test).

No statistical differences between right and left muscle groups were found for each comparison (biceps:  $p=0.32$ ; triceps:  $p=1.00$ ; deltoid:  $p=0.83$ ). Therefore, we grouped the muscles irrespective of the side examined.

In the first step, we compared the muscle strength (MRC scores) of all muscle groups, including those with an MRC score of 5 in all muscles (no paresis). In all MRC scores,



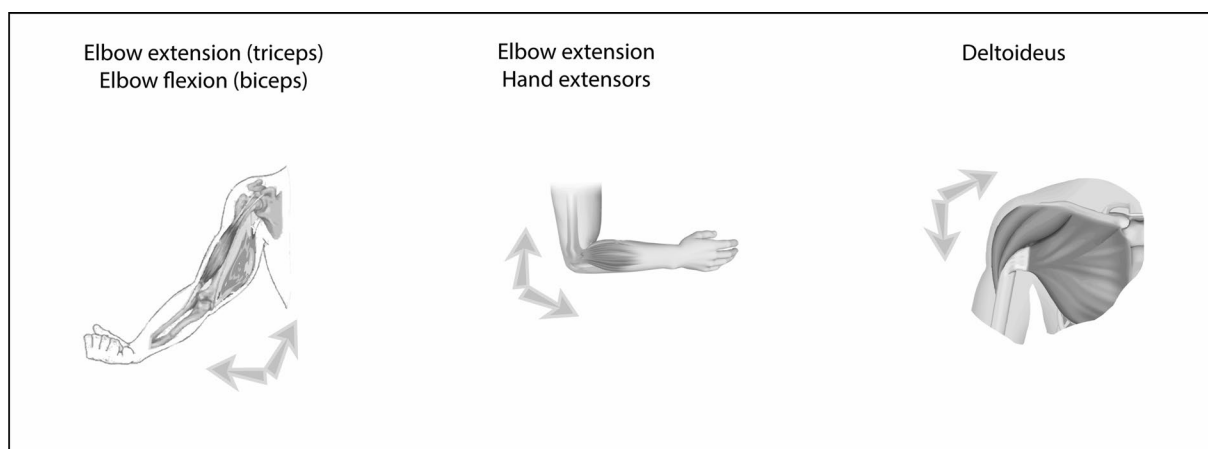

**Fig. 1** Muscle groups tested. The strength of the triceps brachii, biceps brachii, and lateral part of the deltoid muscle were compared

**Table 1** Demographic and clinical characteristics of the cohort

	All patients and muscles	BMRC = 5 in triceps, biceps brachii, and deltoid muscles	BMRC < 5 in at least one muscle (triceps, biceps brachii, and deltoid)
Number of patients	71	38	33
Age of onset (SD)	61.5 (12.4)	65.0 (9.5)	57.8 (14.1)
Age at visit (SD)	63.2 (12.0)	66.52 (8.75)	59.46 (14.1)
Male/female	39/32	17/21	22/11
Onset site			
Bulbar/spinal/thoracic/unknown	20/46/4/1	17/17/3/1	3/29/1/0
Sporadic/familial/unknown	54/2/15	27/0/11	27/2/4
BMI at onset (SD)	25.9 (3.45)	26.0 (3.41)	25.8 (3.57)
BMI at visit (SD)	24.7 (3.3)	24.7 (3.46)	24.7 (3.27)
ALS/FRS (SD)	41.3 (3.83)	41.7 (3.68)	40.8 (4.04)
MRC deltoid muscle			
Right (mean + SD)	4.35 (1.25)	5.0 (0)	3.59 (1.53)
Left (mean + SD)	4.37 (1.33)	5.0 (0)	3.64 (1.68)
MRC biceps brachii			
Right (mean + SD)	4.35 (1.15)	5.0 (0)	3.61 (1.34)
Left (mean + SD)	4.25 (1.24)	5.0 (0)	3.39 (1.4)
MRC triceps brachii			
Right (mean + SD)	4.92 (0.31)	5.0 (0)	4.83 (0.44)
Left (mean + SD)	4.91 (0.41)	5.0 (0)	4.80 (0.59)

we did not see a normal distribution (Sharpino–Wilk test). Therefore, the Wilcoxon test was used to identify significant differences and Spearman's test was used to find correlations. The MRC scores of the biceps and the triceps brachii were significantly different ( $p < 0.001$ ). The same was true for the comparison of the deltoid muscle and the triceps brachii (significant difference with a  $p$  value  $< 0.001$ ) (Fig. 2). By contrast, the differences between the paresis scores for the deltoid and biceps brachii (Fig. 3) were not different ( $p = 0.16$ ), but also showed a significant positive correlation ( $R = 0.84$ ,  $p < 0.001$ ).

In the second step, we analyzed the scores of those patients who had at least one paretic muscle (MRC  $< 5$ ;  $n = 33$ ). In summary, we obtained identical results, even in the smaller group, displaying paresis; there was no statistically significant difference between deltoid and biceps ( $p = 0.16$ ) with a positive correlation ( $R = 0.83$ ,  $p < 0.001$ ), but a statistically significant difference between the triceps and biceps ( $p < 0.001$ ) and between the triceps and deltoid muscles ( $p < 0.001$ ).

## Discussion

We previously showed that the patterns of pareses in ALS mirror the pattern of monosynaptic corticospinal connections in nine muscle groups [20]. However, this pattern does

not comprise the entire pattern of paresis in ALS. Thus, we examined the deltoid muscle because clinical experience tells us that this muscle is one extremity muscle that is known to become heavily affected early on in the disease process. We compared its strength with the neighboring muscles (biceps and triceps brachii) and found that the loss of deltoid muscle strength resembles the decline of biceps strength rather than the decline of triceps brachii strength.

The MRC grading has to be administered and interpreted with caution because it suffers from several limitations [12, 21]. For this reason, as recommended by MacAvoy & Green [21], we also recorded a percentage of normal (assuming the contralateral side was normal) for each muscle tested.

Our cohort was an early ALS cohort (ALS/FRS  $> 40$ ). This explains why about one-half of the patients showed normal functioning in the muscles examined. In the first analysis, we included the results of our examination of 426 muscles, the second included 198/426 affected muscles. In each analysis, we could show that the degree of weakness of the biceps and deltoid resembled each other, but the grading of paresis of the biceps or deltoid and triceps was largely different. This result differs from that of Hamada et al. [10] and Sanpei et al. [29], who concluded that, in ALS, the deltoid muscle was weaker than either the biceps or triceps brachii or both; but their findings may be attributable to the fact that the authors grouped (evaluated) the biceps and triceps muscles together.



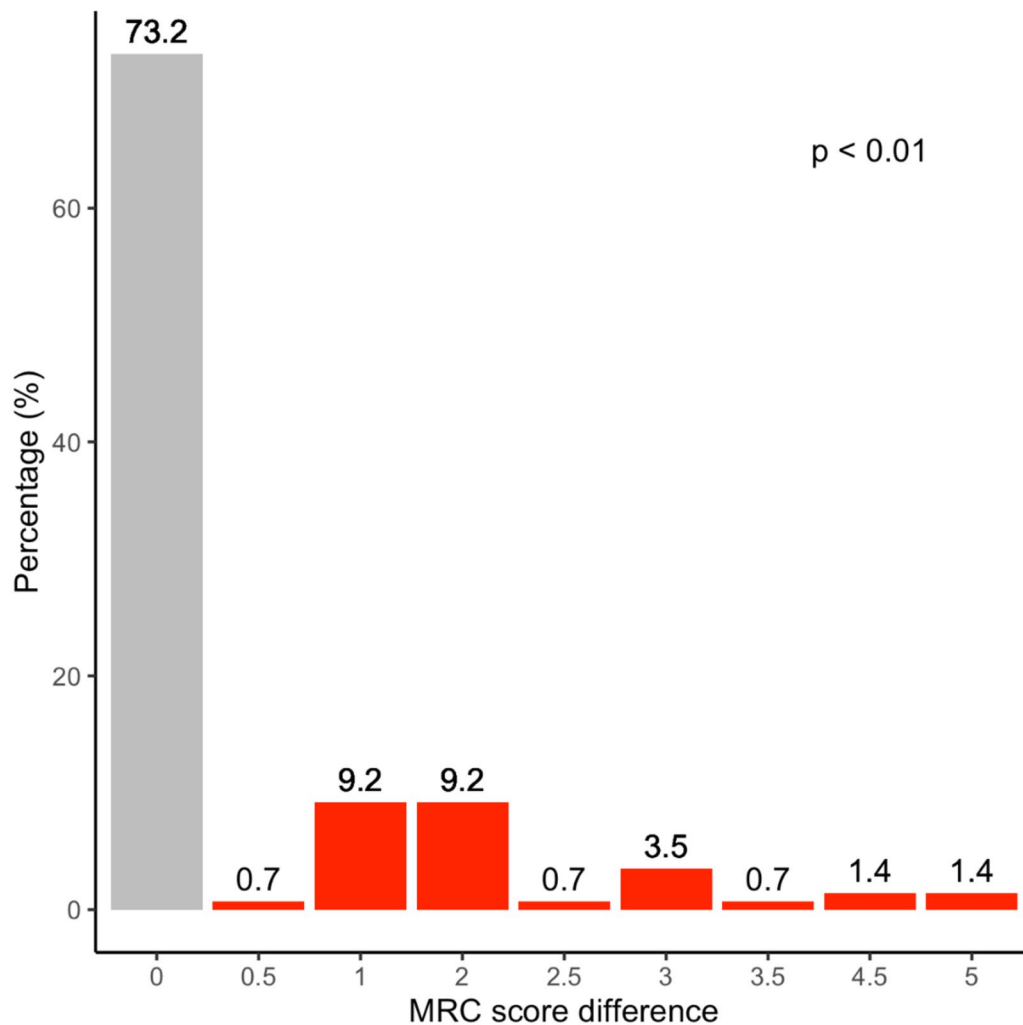

**Fig. 2** The BMRC Score of the lateral deltoid is compared with elbow extension (triceps brachii) in  $N=71$  patients. In 26.8% of patients, the triceps was stronger than the deltoid, in 73.2% we found

no difference, and in no individual was the triceps stronger than the deltoid. The difference attained statistical significance ( $p < 0.01$ )

The strength of the corticospinal connectivity of the deltoid muscle in healthy controls was studied previously by Colebatch et al. [5]. Using electrical and magnetic stimulation techniques of the human cortex, they showed that the deltoid muscle has much greater monosynaptic corticospinal input than the pectoralis major. Clinically, however, the pectoralis major is difficult to study because strength measurements are confounded by the contraction of other muscles. The authors of that electrophysiological study concluded that “the strength of the connections to the deltoid assessed by this method is similar to that of an intrinsic muscle of the hand and significantly larger than that to its antagonist, pectoralis” [5]. A subsequent electrophysiological study by de Noordhout et al. [6] confirmed these findings for the deltoid muscle and also for the pectoralis major and trapezius muscles in humans. Using transcranial magnetic

stimulation, in which biceps and deltoid motoneuron pools in controls were more easily and extensively recruited than triceps motoneurons (i.e., biceps > deltoid > triceps brachii) under active conditions, Brouwer & Hopkins-Rosseel [4] concluded that this pattern of activity is consistent with the known pattern of projections of the rapidly conducting primate corticospinal tract [27].

We compared the strength of the deltoid to that of the biceps brachii in ALS. The degree of paresis was similar—much in line with previous electrophysiological studies performed in humans [25, 26]. Our finding is at least complementary to previous findings and their interpretations [1, 7, 14, 20, 31, 32]. It also adds evidence to the hypothesis that muscles monosynaptically supplied by the cortex are more vulnerable to the disease process. In the meantime, it also has been shown that another separate



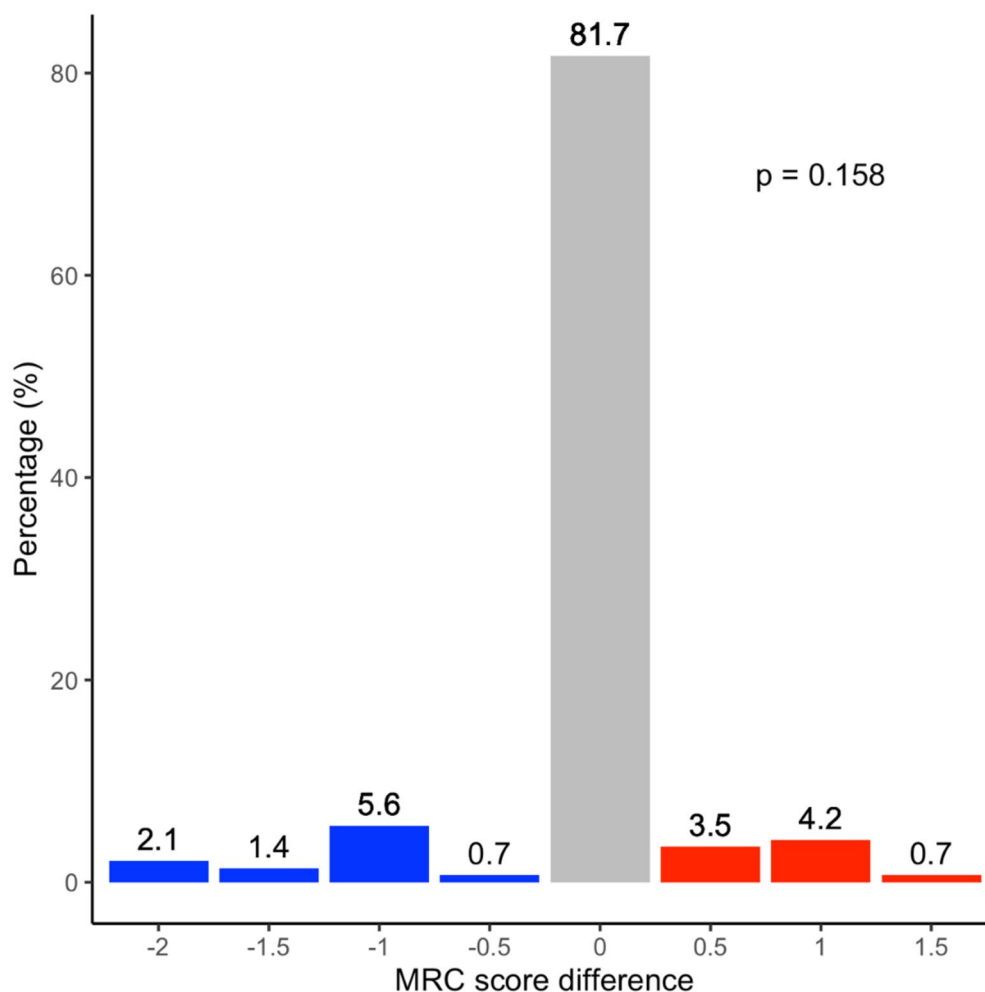

**Fig. 3** The BMRC Score of the lateral deltoid compared with elbow flexion (biceps brachii) in  $N=71$  patients. In 81.7% of patients, both muscles developed the same strength on the BMRC scale, in 9.8% the

biceps was weaker, and in 8.4% the deltoid was weaker. The difference was not statistically significant ( $p=1.00$ )

anterior horn cell disease, spinal muscular atrophy, displays a distinct pattern of paresis [9, 30]

Our results are not entirely surprising, given clinical experience and knowledge regarding corticospinal connectivity. The deltoid paresis in ALS is part of a cortical, monosynaptic pattern of paresis. This, in turn, leads to several potential additional implications:

1. How are we to explain the thoracic form of ALS [13] with its two subforms (erector spinae, diaphragm)? The combination of neurophysiological studies of corticospinal connections and neuroradiological quantitative assessment of muscle atrophy [33] might bring this challenge closer to a solution.
2. Similar studies should be performed in bulbar muscles, in particular those of the tongue [23].

**Funding** Open Access funding enabled and organized by Projekt DEAL.

**Data availability** The data that support the findings of this study are obtainable from the corresponding author upon reasonable request.

## Declarations

**Conflicts of interest** None.

**Open Access** This article is licensed under a Creative Commons Attribution 4.0 International License, which permits use, sharing, adaptation, distribution and reproduction in any medium or format, as long as you give appropriate credit to the original author(s) and the source, provide a link to the Creative Commons licence, and indicate if changes were made. The images or other third party material in this article are included in the article's Creative Commons licence, unless indicated otherwise in a credit line to the material. If material is not included in the article's Creative Commons licence and your intended use is not

permitted by statutory regulation or exceeds the permitted use, you will need to obtain permission directly from the copyright holder. To view a copy of this licence, visit <http://creativecommons.org/licenses/by/4.0/>.

## References

- Braak H, Brettschneider J, Ludolph AC et al (2013) Amyotrophic lateral sclerosis – a model of corticofugal axonal spread. *Nat Rev Neurol* 9:708–714
- Brettschneider J, Del Tredici K, Toledo JB et al (2013) Stages of pTDP-43 pathology in amyotrophic lateral sclerosis. *Ann Neurol* 74:20–38
- Brooks BR, Miller RG, Swash M et al (2000) World Federation of Neurology Research Group on Motor Neuron Diseases. El Escorial revisited: revised criteria for the diagnosis of amyotrophic lateral sclerosis. *Amyotroph Lateral Scler Other Motor Neuron Disord* 1:293–299
- Brouwer B, Hopkins-Rossee DH (1997) Motor cortical mapping of proximal upper extremity muscles following spinal cord injury. *Spinal Cord* 35:205–212
- Colebatch JG, Rothwell JC, Day BL et al (1990) Cortical outflow to proximal arm muscles in man. *Brain* 113:1843–1856
- de Noordhout AM, Rapisarda G, Bogacz D, Gérard P, De Pasqua V, Pennisi G, Delwaide PJ (1999) Corticomotoneuronal synaptic connections in normal man: an electrophysiological study. *Brain* 122:1327–1340
- Eisen A, Braak H, Del Tredici K et al (2017) Cortical influences drive amyotrophic lateral sclerosis. *J Neurol Neurosurg Psychiatry* 88:917–924
- Eisen A, Kuwabara S (2012) The split hand syndrome in amyotrophic lateral sclerosis. *J Neurol Neurosurg Psychiatry* 83:399–403
- Günther R, Neuwirth C, Koch JC et al (2019) Motor Unit Number Index (MUNIX) of hand muscles is a disease biomarker for adult spinal muscular atrophy. *Clin Neurophysiol* 130:315–319
- Hamada Y, Kanbayashi T, Takahashi K et al (2022) Weak shoulder and arm sparing signs in amyotrophic lateral sclerosis. *Muscle Nerve* 65:311–316
- Iwatsubo T, Kuzuhara S, Kanemitsu A et al (1990) Corticofugal projections to the motor nuclei of the brainstem and spinal cord in humans. *Neurology* 40:309–312
- James MA (2007) Use of the medical research council muscle strength grading system in the upper extremity. *J Hand Surg Am* 32:154–156
- Kandler K, Witzel S, Eder K, Rothenbacher D, Nagel G, Peter RS, Schuster J, Dorst J, Rosenbohm A, Ludolph AC (2022) ALS registry study group. Phenotyping of the thoracic-onset variant of amyotrophic lateral sclerosis. *J Neurol Neurosurg Psychiatry* 93:563–565. <https://doi.org/10.1136/jnnp-2021-326712>
- Khalaf R, Martin S, Ellis C et al (2019) Relative preservation of triceps over biceps strength in upper limb-onset ALS: the “split elbow.” *J Neurol Neurosurg Psychiatry* 90:730–733
- Kuypers HGJM (1958) Corticobulbar connections to the pons and lower brainstem in man. *Brain* 81:364–388
- Kuypers HG (1964) The descending pathways to the spinal cord, their anatomy and function. *Prog Brain Res* 11:178–202
- Kuypers HGJM (1981) Anatomy of the descending pathways. In: Brookhart JM, Mountcastle VB, Brooks VB (eds) *Handbook of physiology*, vol 2. American Physiological Society, Bethesda MD, pp 597–666
- Landgren S, Phillips CG, Porter R (1962) Minimal synaptic actions of pyramidal impulses on some alpha motoneurons of the baboon's hand and forearm. *J Physiol* 161:91–111
- Lemon RN (2008) Descending pathways in motor control. *Annu Rev Neurosci* 31:195–218
- Ludolph AC, Emilian S, Dreyhaupt J et al (2020) Pattern of paresis in ALS is consistent with the physiology of the corticomotoneuronal projections to different muscle groups. *J Neurol Neurosurg Psychiatry* 91:991–998
- MacAvoy MC, Green DP (2007) Critical reappraisal of Medical Research Council muscle testing for elbow flexion. *J Hand Surg Am* 32:149–153
- Menon P, Kiernan MC, Vucic S (2014) ALS pathophysiology: insights from the split-hand phenomenon. *Clin Neurophysiol* 125:186–193
- Northall A, Mukhopadhyay B, Weber M et al (2022) An automated tongue tracker for quantifying bulbar function in ALS. *Front Neurol* 13:838191
- Olivier E, Baker SN, Nakajima K et al (2001) Investigation into non-monosynaptic corticospinal excitation of macaque upper limb single motor units. *J Neurophysiol* 86:1573–1586
- Palmer E, Ashby P (1992) Corticospinal projections to upper limb motoneurons in humans. *J Physiol* 448:397–412
- Petersen NT, Taylor JL, Gandevia SC (2002) The effect of electrical stimulation of the corticospinal tract on motor units of the human biceps brachii. *J Physiol* 544:277–284
- Phillips CG (1967) Corticomotoneuronal organization. Projection from the arm area of the baboon's motor cortex. *Arch Neurol* 17:188–195
- Rathelot JA, Strick PL (2009) Subdivisions of primary motor cortex based on cortico-motoneuronal cells. *Proc Natl Acad Sci USA* 106:918–923
- Sanpei Y, Yasuda K, Takahashi Y, Hanazono A, Sugawara M, Iijima K (2024) Evaluation of the applicability of weak shoulder and arm sparing signs in amyotrophic lateral sclerosis by multiple neurologists and neurology residents: a single-center study. *Muscle Nerve* 70:761–765. <https://doi.org/10.1002/mus.28216>
- Uzelac Z, Schwäble B, Dorst J et al (2024) Pattern of pareses in 5q-spinal muscular atrophy (SMA). *Ther Adv Neurol Disord* 17:17562864241263420
- Vucic S (2019) Split elbow sign: more evidence for the importance of cortical dysfunction in ALS. *J Neurol Neurosurg Psychiatry* 90:729
- Weber M, Eisen A, Stewart H et al (2000) The split hand in ALS has a cortical basis. *J Neurol Sci* 180:66–70
- Wimmer N, Müller H-P, Metze P et al (2024) The central pattern of weakness of ALS: morphological correlates in whole body MRI. *Ann Clin Translat Neurol* 11:1000–1010